Ureterabgangsstenose 3/3

Schnittführung

offen

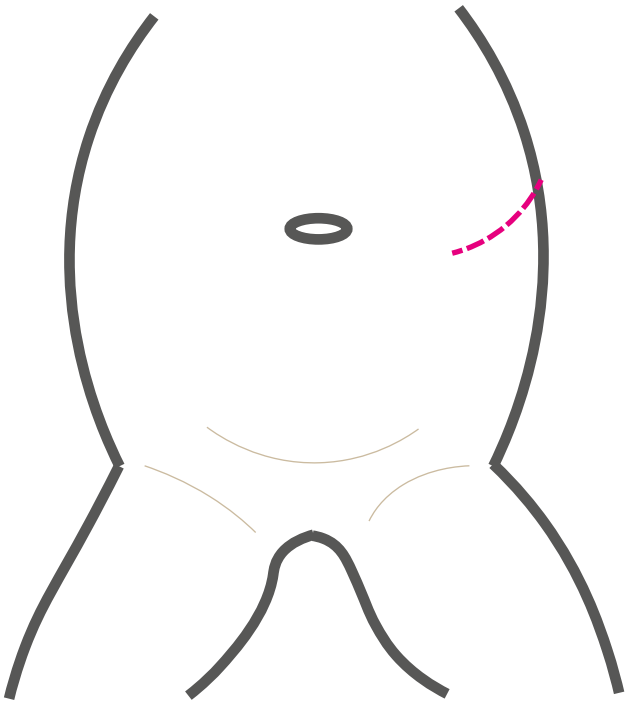

laparoskopisch

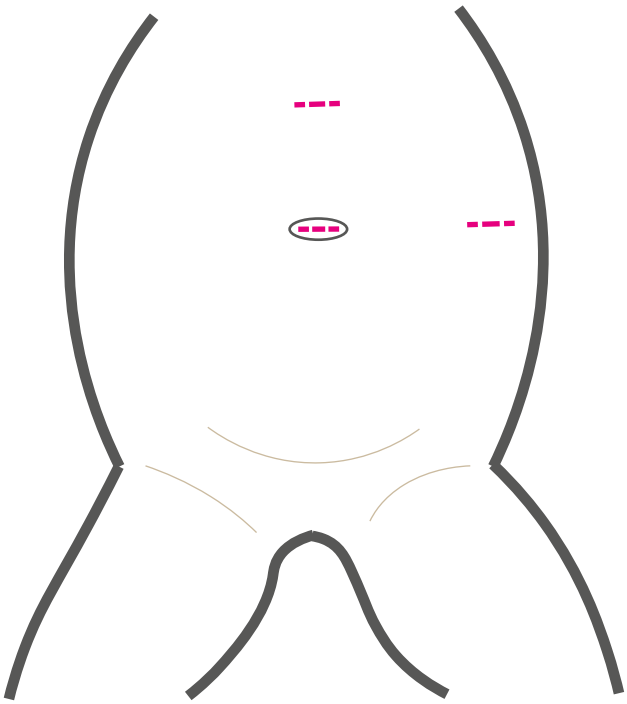

©Malte Krönig, Uniklinik Freiburg